Case Report DOI: 10.6003/jtad.17111c1

# **Eccrine Porocarcinoma Affecting An Unusual** Site: Frontoparietal Scalp

Pınar İncel Uysal<sup>1\*</sup>, MD, Başak Yalçın<sup>1</sup>, MD, Esra Özhamam<sup>2</sup>, MD

Address: 'Ankara Numune Training and Research Hospital, Dermatology Department, 'Pathology Department,

E-mail: pinarincel@hotmail.com

\* Corresponding Author: Dr. Pinar Ince Uysal, Ankara Numune Training and Research Hospital, Dermatology Department, Ankara, Turkey

Published:

J Turk Acad Dermatol 2017; 11 (1): 17111c1

This article is available from: http://www.jtad.org/2017/1/jtad17111c1.pdf Keywords: Eccrine neoplasia, porocarcinoma, poroid neoplasms

### **Abstract**

Observation: Eccrine porocarcinoma is a rare malignant sweat gland neoplasm which may occur de novo or arise in a preexisting eccrine poroma. We describe a case with eccrine porocarcinoma of the scalp arising from eccrine poroma in a 74 year-old man. He was treated with wide local excision without any reccurence after 1 year follow-up.

### Introduction

Eccrine porocarcinoma [EPC] is a very rare cutaneous neoplasm which originates from the cells of acrosyringeum of the eccrine sweat gland. It was first described by Pinkus and Mehregan in 1963 with the term of 'epidermotropic eccrine carcinoma [1]. The exact pathogenesis of the disorder remains unclear though radiation and immunosuppressive agents were suggested to be the main triggers of malignant transformation of eccrine poroma [2, 3]. EPC which is the malignant counterpart of eccrine poroma may present in mid-life, but typically it affects elderly patients [4]. It may present with variable clinical forms including erythematous or violeaceous, ulcerated, bleeding or asymptomatic, cauliflower like papules or nodules. Most of the EPC lesions occur on the lower extremities followed by trunk, head, upper extremities, and neck in decreasing frequency. Scalp is the primary affected site rarely [5, 6]. Scalp

located EPC lesions mostly seen in occipital region however there are also reports of EPC affecting frontoparietal site in the literature [**7**, **8**].

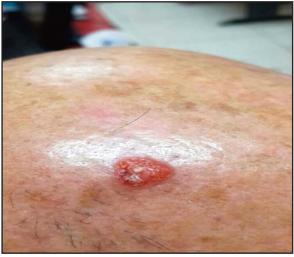

Figure 1. Verrucous nodulo-ulcerative lesion on the right frontoparietal scalp

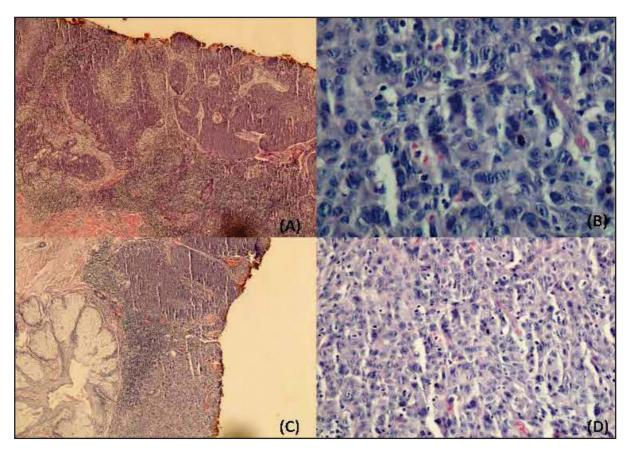

**Figures 2A**, **B**, **C**, **and D**. Histopathological examination reveals interconnected epithelial downgrowths comprised predominantly of monomorphic basaloid cells and multiple foci of attachment to the epidermis of these epithelial bands (A), note the marked pleomorphic tumor cells and conspicuous mitoses in some areas(B,D), porocarcinoma arising in prexistent eccrine poroma (C). Original magnifications A;C: x40, B;D:x100, H&E

## **Case Report**

74 year-old otherwise healthy male, presented to us with a gradually swelling of smaller lesion with a-year duration, over right frontoparietal region. His family history was unremarkable. He indicated that the preexisting lesion was present for about 10 years. The lesion was non-tender painless erythematous nodule with vegetative oozing surface. It was located on actinic damaged alopecic skin of scalp (Figure 1). His general and systemic examination was normal. Complete blood count, biochemical parameters and skull x-ray were normal. Erosion of calvarium or intracranial extension was not detected. Basal cell carcinoma, squamous cell carcinoma, verruca vulgaris were included in differential diagnosis. Wide local excision with primary closure was done. The specimen showed a without skin coverage mass measuring 2.1x1.7x0.5 cm. The tumoral nests composed of uniformly small basaloid cuboidal cells arising from epidermis and including tubular structures and cystic spaces in some areas were detected on microscopic examination (Figure 2A B and C). Some sections presented cytologic atypia as well

as infiltrative growth pattern (**Figures 2B and D**). Eccrine porocarcinoma within a eccrine poroma was observed (**Figure 2C**). The histopathological examination provided the diagnosis of eccrine porocarcinoma. Clinical examination and imaging analyses did not reveal any evidence of lymph node involvement or distant metastasis. No recurrence was observed during a 1-year follow up after surgery.

## Discussion

EPC is a rare tumor to diagnose primarily based on clinical presentation especially in the case of atypical location. Therefore the role of the histopathological examination along with immunohistochemistry in determining the diagnosis is key. Scalp EPC is still one of the uncommon presentations of the tumor [9, 10, 11, 12]. Apart from the propensity for local reccurence and metastases, ECP those affecting scalp have potential risks

such as involvement of periosteum, calvarium and eventually compression brain lobes [13]. Even though it is commonly seen in occipital region, there are also a few reports of frontoparietal location as the case presented here [7, 8].

Malignant transformation of eccrine poroma to porocarcinoma is well-known process however exact mechanism of this transformation has not been documented yet. Disorders causing immune deficiency including HIV, organ transplantation and diabetes are associated with eccrine porocarcinoma [14]. Trauma or radiation induced eccrine poromas are reported in literature [15, 16]. It has been suggested that radiation and trauma might contribute the malignant transformation to eccrine porocarcinoma [2, 3]. Clinical progression and histopathological findings revealed that our patient had eccrine porocarcinoma arising in preexisting eccrine poroma. Our case was healthy person without any immune deficiency, history of trauma or malignancy. The possible role of UV in the aetiology of EPC has been discussed in the literature [17]. On the other hand existence of EPC within area of Bowen disease has been reported [18]. In the light of the case presented here, we may speculate that UV induced damage has facilitated the progression of eccrine poroma. However, future studies are needed to unveil the exact pathogenic link between UV damage and ECP. In conclusion, because of aggressive behaviour and lack of distinct clinical appearance of this rare tumor we discussed this case to emphasize inclusion of the tumor in the list of differential diagnosis of exophytic tumors of scalp, in particular elderly patients with actinic damage.

## References

- Pinkus H, Mehregan AH. Epidermotropic Eccrine Carcinoma. A Case Combining Features of Eccrine Poroma and Paget's Dermatosis. Arch Dermatol 1963; 88: 597-606. PMID: 14060075
- Requena L, Sanchez M, Aguilar A, Ambrojo P, Sanchez Yus E. Periungual porocarcinoma. Dermatologica 1990; 180: 177-180. PMID: 2160378
- Nemoto I, Akiyama N, Aoyagi S, Nomura T, Shimizu H. Eccrine porocarcinoma and eccrine poroma arising in a scar. Br J Dermatol 2004; 150: 1232-1233. PMID: 15214932
- Gerber PA, Schulte KW, Ruzicka T, Bruch-Gerharz D. Eccrine porocarcinoma of the head: an important differential diagnosis in the elderly patient. Dermatology 2008; 216: 229-233. PMID: 18182815

- Chang O, Elnawawi A, Rimpel B, Asarian A, Chaudhry N. Eccrine porocarcinoma of the lower extremity: a case report and review of literature. World J Surg Oncol 2011; 9: 94. PMID: 21859481
- Masamatti SS, Narasimha A, Bhat A, Chowdappa V. Eccrine Porocarcinoma of the Scalp: A Rare Case Report with Review of Literature. J Clin Diagn Res 2016; 10: ED15-16. PMID: 26894080
- Rana RE VS, Puri VA, Baliarsing AS. Sweat gland tumour (eccrine porocarcinoma) of scalp: A rare tumour. Indian J Plast Surg 2005; 38: 51-53.
- 8. Permi HS, Bhat SP, Prasad HLK, Bhat VS. Eccrine porocarcinoma of scalp: an uncommon tumor at an unusual site. Indian J Surg Oncol 2011; 2: 145-147. PMID: 22693407
- 9. Pal S, Phukan JP, Sengupta S, Sengupta S, Sinha A. Eccrine Porocarcinoma of Scalp: a Rare Case Report. Iran J Pathol 2015; 10: 65-68. PMID: 26516328
- 10. Köse R, Çoban YK, Çıralık H. Eccrine porocarcinoma arising from preexisting eccrine poroma of the scalp after radiotherapy for cervical cancer. Dermatol Online J 2006; 12: 18. PMID: 17083898
- 11. Ekmekci S, Lebe B. Eccrine porocarcinoma of the scalp]. Turk Patoloji Derg 2013; 29: 156-159. PMID: 23661356
- 12. Jeon H, Smart C. An unusual case of porocarcinoma arising on the scalp of a 22-year-old woman. Am J Dermatopathol 2015; 37: 237-239. PMID: 25062260
- 13. Ritter AM, Graham RS, Amaker B, Broaddus WC, Young HF. Intracranial extension of an eccrine porocarcinoma. Case report and review of the literature. J Neurosurg 1999; 90: 138-140. PMID: 10413167
- 14. Zeidan YH, Zauls AJ, Bilic M, Lentsch EJ, Sharma AK. Treatment of eccrine porocarcinoma with metastasis to the parotid gland using intensity-modulated radiation therapy: a case report. J Med Case Rep 2010; 4: 147. PMID: 20492705
- 15. Kurokawa M, Amano M, Miyaguni H, et al. Eccrine poromas in a patient with mycosis fungoides treated with electron beam therapy. Br J Dermatol 2001; 145: 830-833. PMID: 11736912
- Penneys NS, Ackerman AB, Indgin SN, Mandy SH.
  Eccrine poroma: two unusual variants. Br J Dermatol 1970; 82: 613-615. PMID: 5431563
- 17. Mahomed F, Blok J, Grayson W. The squamous variant of eccrine porocarcinoma: a clinicopathological study of 21 cases. J Clin Pathol 2008; 61: 361-365. PMID: 17704263
- 18. Lowney AC, Mc Aleer MA, O'Connor K, Fitzgibbon JF, Bourke JF. Eccrine porocarcinoma arising within an area of Bowen disease. Clin Exp Dermatol 2012; 37: 136-138. PMID: 21973218